A Case Report on the Presentation of Pulmonary Langerhans Cell Histiocytosis

Shen, Justin ZY MS[1]; Gautam, Vivek MD[2]; Nasr, Simin MD[2]

1. A.T. Still University School of Osteopathic Medicine, Arizona, USA
2. The Wright Center for GME, Scranton, PA

Abstract:

Pulmonary Langerhans Cell Histiocytosis (PLCH) is a rare disorder of the lungs characterized by the accumulation of CD1a+ cells in loosely formed granulomas in small airways. A patient with PLCH commonly presents with a smoking history with peak onset between 20 to 40 years of age. PLCH outcomes show a shorter survival rate than the general population and require lung transplantation for survival. In this report, we describe a 42-year-old Caucasian female who presents with a unique episode of bilateral spontaneous pneumothorax and shortness of breath. Pathological samples of the pulmonary biopsy showed Langerhans cells stained positive for CD1a and S100, consistent with the diagnosis for PLCH. The patient was further counseled on smoking cessation with eventual symptom improvement.

Introduction:

Pulmonary Langerhans Cell Histiocytosis is characterized by the accumulation of CD1a+ cells in granulomas of the small airway leading to the destruction of respiratory bronchioles and affecting individuals between the ages of 20 to 40 years old [1,2]. Patients with PLCH may present with respiratory symptoms, including nonproductive cough, dyspnea, fatigue, fever, weight loss, and pleuritic chest pain. Further, approximately 30% to 45% of patients with PLCH presented with spontaneous pneumothorax [3,4]. In addition, patients with PLCH in the early stages may present with nodules between 1 mm to 10 mm on chest radiography and eventually thick-walled or thin-walled cysts in a later stage of PLCH [5]. In this report, we will discuss the case of a middle-aged woman who spontaneously developed a pneumothorax, later discovered as secondary to Pulmonary Langerhans Cell Histiocytosis (PLCH).

Case Presentation:

A 42-year-old Caucasian female with no significant past medical history, except for being a 25-pack-year smoker, presented to her local urgent care with shortness of breath, chest pain, and cough. She was later prescribed Keflex (Cephalexin) under the impression of bacterial pneumonia. However, after two weeks, the patient still presented with her initial symptoms with no improvements from her antibiotics. She was advised to go to her nearest local emergency department when she presented at her urgent care facility a second time. At the emergency department, she was discovered to have a left-sided pneumothorax via chest radiograph and was eventually placed on nebulizer treatment (Albuterol-Ipratropium) along with a left-sided chest tube placement. The patient was later transferred to a higher care facility for further assessment.

Upon further management, the patient was later discovered to have another spontaneous pneumothorax occurring on the right side for which a chest tube was appropriately placed. The patient underwent further surgical biopsy of the left upper lobe, left lingula wedge, and left pleura peel preserved in a formalin container. On microscopic examination, there was the presence of

cellular proliferation composed of Langerhans cells admixed with eosinophils, macrophages, and lymphocytes. With immune histochemical staining, the Langerhans cells were highlighted by CD1a (Figure 1), and S100 markers (Figure 2), directing the diagnosis of PLCH. Further inspection presented no evidence of Lymph Angioleiomyomatosis (LAM) due to negative HMB45 staining. Eventually, the patient was stable enough to have the left-sided chest tube removed while the right-sided pigtail catheter remained in place for drainage of serosanguineous fluid.

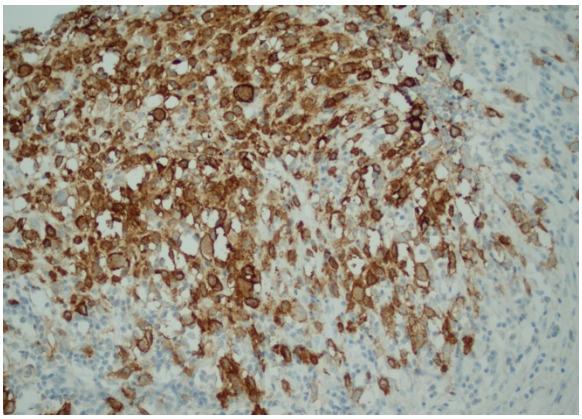

Figure 1: 20X CD1a staining.

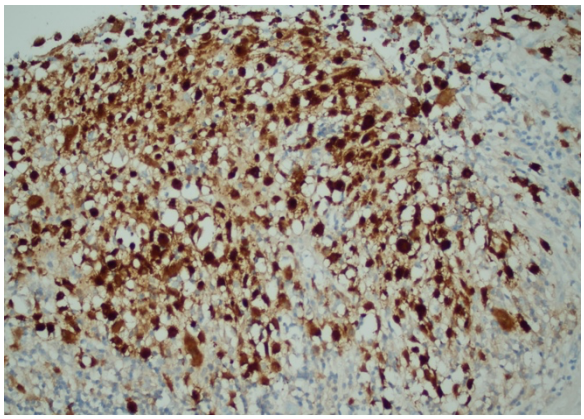

Figure 2: 20X S100 staining.

Upon diagnosis and stabilization, the patient was discharged on supplemental oxygen, albuterol-ipratropium, and guaifenesin for symptomatic management of dyspnea and cough. She was further provided nicotine patches with the aim of smoking cessation to prevent the further progression of her PLCH diagnosis. After discharge, the patient had her right-sided pigtail catheter removed from the outpatient surgical center. During follow-up in the outpatient center, the patient had stopped smoking and was slowly weaning off oxygen supplementation with significant improvement from her initial symptoms.

Discussion:

PLCH commonly presents with nonproductive cough, dyspnea, fatigue, fever, weight loss, and pleuritic chest pain [4]. In one case-series study including 7 individuals, it was found that all had presentations of shortness of breath, and 4/7 had a productive cough. One individual was found to have rales upon auscultation [6]. The initial presentation of shortness of breath and rales on physical examination may explain why our patient initially may have been suspected of a pulmonary infection which led to her being treated with cephalexin from the beginning. Further, it has been reported that pneumothorax complication was seen in 16 of 102 patients with confirmed PLCH [7]. However, what made the presentation of pneumothorax in our case interesting is the occurrence of bilateral pneumothorax, which has been shown to be rare and fatal [8].

The current prevalence of Langerhans Cell Histiocytosis (non-pulmonary) is 12/1,000,000. However, the prevalence of PLCH is unknown due to asymptomatic presentation. In Japan, it has been reported that PLCH prevalence is 0.07/100,000 in women and 0.27/100,000 in men [1,9].

Pulmonary biopsy, whether from surgical or bronchoscopy, is required to make a definitive diagnosis for PLCH [1]. Diagnosing PLCH requires immune histochemical staining with monoclonal antibodies against CD1a or with electron microscopy with a presentation of Birbeck

granules [2]. In the case of our patient, her PLCH diagnosis was confirmed by surgical pulmonary biopsy with positive immune histochemical staining for CD1a along with S100.

Smoking causes Langerhans cells to accumulate in the lungs, eventually leading to PLCH [10]. Therefore, it is important to encourage smoking cessation as a part of therapy management. Further treatment should include Prednisone 0.5-1.0 mg/kg daily for progressive PLCH disease, although the efficacy remains unclear [1]. In patients with PLCH and reactive airway disease, a trial of inhaled corticosteroids along with long-acting β2 agonists may provide some benefit [11]. However, in the case of our patient, she was treated with albuterol-ipratropium, a short-acting β2 agonist and short-acting muscarinic antagonist, which has provided symptomatic relief. Aside from smoking cessation and steroid use in the management of PLCH, Cladribine, a purine analog that reduces DNA synthesis via inhibition of DNA polymerase, has been shown to improve dyspnea in 4 of 5 patients with PLCH [12]. Arguments have been made regarding PLCH as rather neoplastic; especially due to the BRAFV600E mutation noted in Langerhans Cell Histiocytosis. This has led to the use of BRAF inhibitors as a tactic for the stabilization of PLCH [1]. Specifically, a study showed 14 individuals with LCH with BRAFV600E mutation treated with Vemurafenib resulted in 6 of 14 treatment responses [13].

Conclusion:

In this case report, our patient presented with the initial impression of bacterial pneumonia. She was subsequently started on antibiotics, her symptoms, however, had worsened. Eventually, on workup, she was found to have bilateral pneumothorax. On further pathologic biopsy, our patient was diagnosed with PLCH based on positive CD1a and S100 immunohistochemical staining. The initial clinical features of PLCH may include cough, dyspnea, and fever which can be mistaken as possible pneumonia from initial impression, as in the case of our patient. This shows how PLCH can initially be mistaken for pneumonia. PLCH still remains rare in its prevalence and diagnosis is rather made based on incidental findings from images or the presentations of spontaneous pneumothorax which require further investigation with pulmonary biopsy. This case shows the importance of having a broader differential when presented with symptoms of pneumonia and how; although rare, PLCH should still be considered a part of differential diagnosis when presented with pneumonia.

Acknowledgment:

Dr. Hongbing Deng for providing pathologic images.

References:

1. Vassallo, R., et al. “Current understanding and management of pulmonary Langerhans cell histiocytosis”. Thorax. 72(2017):937-945.
2. Tazi, A. “Adult pulmonary Langerhans’ cell histiocytosis”. Eur Respir J. 27(2006):1272-1285.
3. Vassallo, R., et al. “Clinical outcomes of pulmonary Langerhans’-cell histiocytosis in adults”. N Engl J Med. 346(2002):484-490.
4. Radzikowska, E. “Update on pulmonary langerhans cell histiocytosis”. Front Med. 7(2020):582581.
5. Castoldi, MC., et al. “Pulmonary langerhans cell histiocytosis: The many faces of presentation at initial CT scan”. Insights Imaging. 5(2014):483-492.
6. Wei, P., et al. “Pulmonary langerhans cell histiocytosis: Case series and literature review”. Medicine. 93(2014):e141.
7. Mendez, JL., et al. “Pneumothorax in pulmonary Langerhans cell histiocytosis”. Chest. (125)2004:1028-1032.
8. Nakhla, H., et al. “Sudden death of a patient with pulmonary Langerhans cell histiocytosis”. Arch Pathol Lab Med. 129(2005):798-799.
9. Girschikofsky, M., et al. “Management of adult patients with Langerhans cell histiocytosis: recommendations from an expert panel on behalf of Euro-Histio-Net”. Orphanet J Rare Dis. 8(2013):72.
10. Casolaro, MA., et al. “Accumulation of langerhans’ cells on the epithelial surface of the lower respiratory tract in normal subjects in association with cigarette smoking”. Am Rev Respir Dis. 137(1988):406-411.
11. Lorillon, G., et al. “How I manage pulmonary Langerhans cell histiocytosis”. Eur Respir Rev. 26(2017).
12. Grobost, V., et al. “Effectiveness of cladribine therapy in patients with pulmonary Langerhans cell histiocytosis”. Orphanet J Rare Dis. 9(2014):191.
13. Hyman, DM., et al. “Vemurafenib in multiple nonmelanoma cancers with BRAFV600 mutations”. N Engl J Med. 373(2015):726-736.